

Possible Causes Of Limping In Children



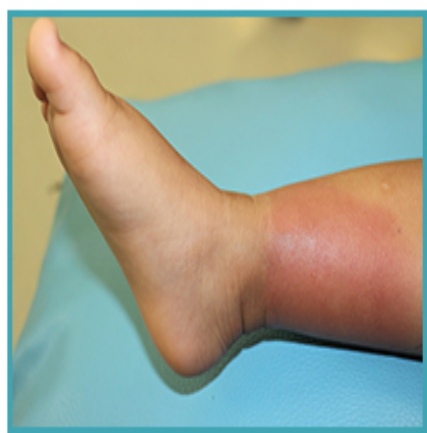

Bone infections

Juvenile arthritis



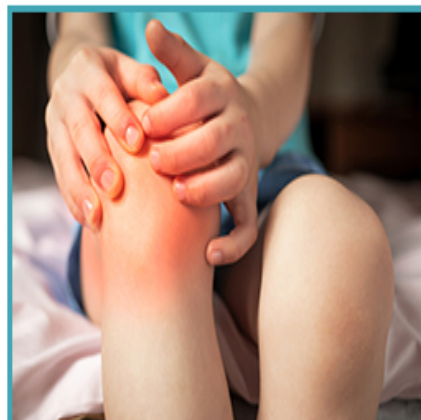

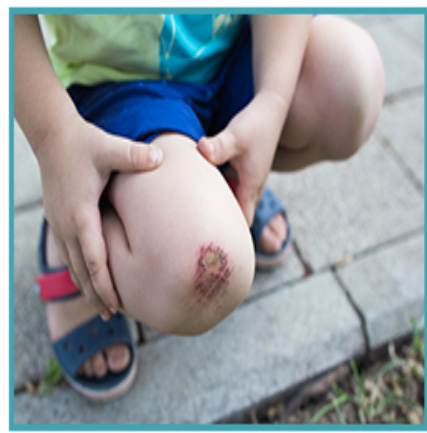

Physical injury

Transient synovitis
or irritable hip



Legg-Calve-Perthes

Slipped capital
femoral epiphysis
(SCFE)

