



COMPLICATIONS OF **UNTREATED** PERIORBITAL CELLULITIS



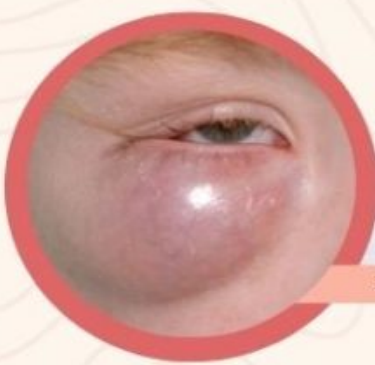

Orbital cellulitis

Image source: Moran Eye Center



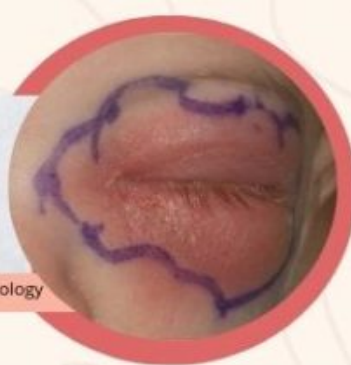

Orbital abscess

Image source: American Academy of Ophthalmology



Vision loss

Image source: Shutterstock



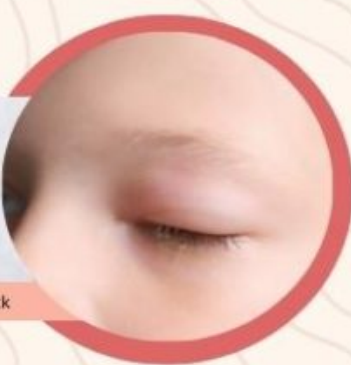

Subperiosteal abscess

Image source: Shutterstock



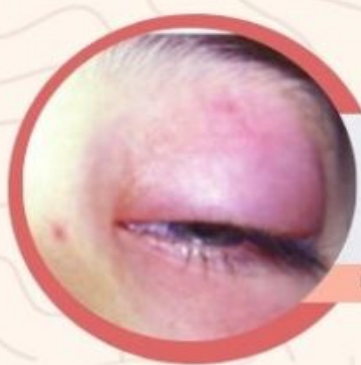

Cavernous
sinus thrombosis

Image source: Stanford School of Medicine



Intracranial
infections such
as meningitis

Image source: Shutterstock

Reference:

1. Periorbital Cellulitis; National Institutes of Health